Instant Pattern Recognition

Paul K. Shitabata, M.D.

Dermatopathology Institute



I don't know what this is but it sure looks like something that has a name!

Famous Surgical Pathologist

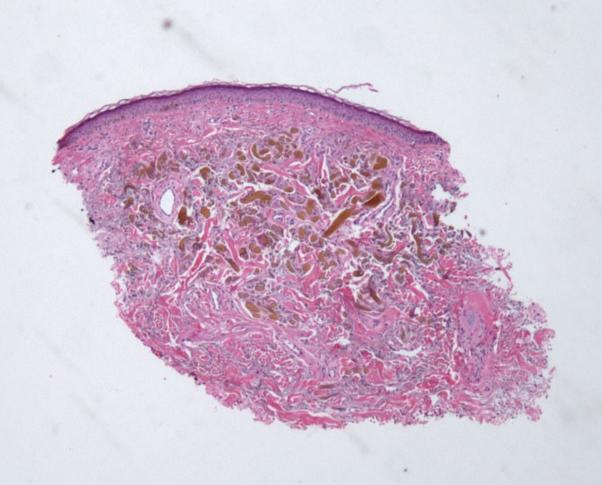

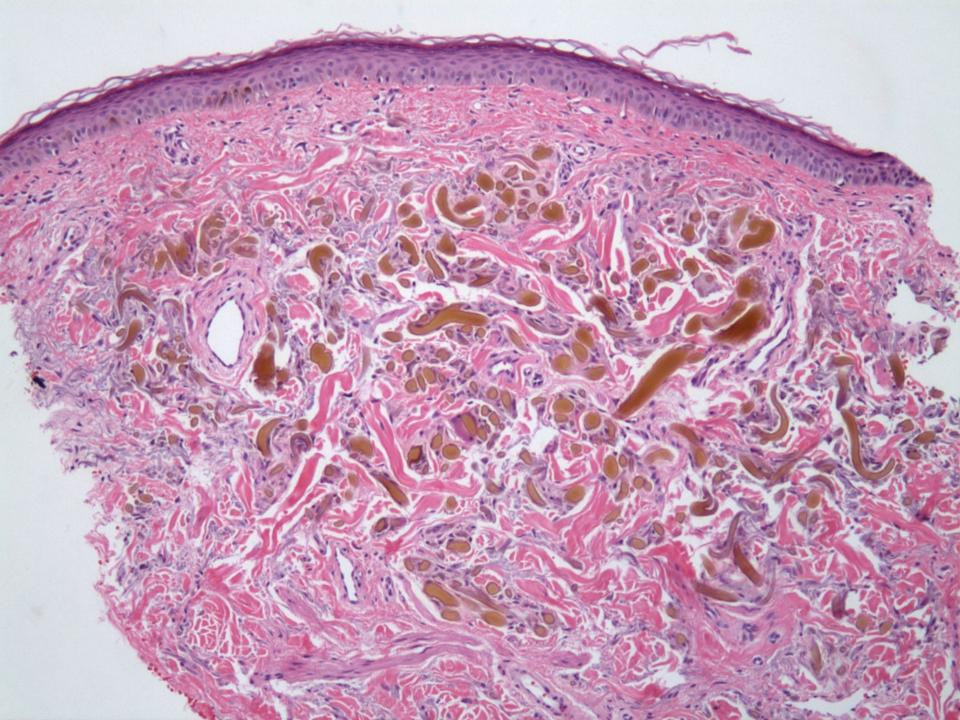

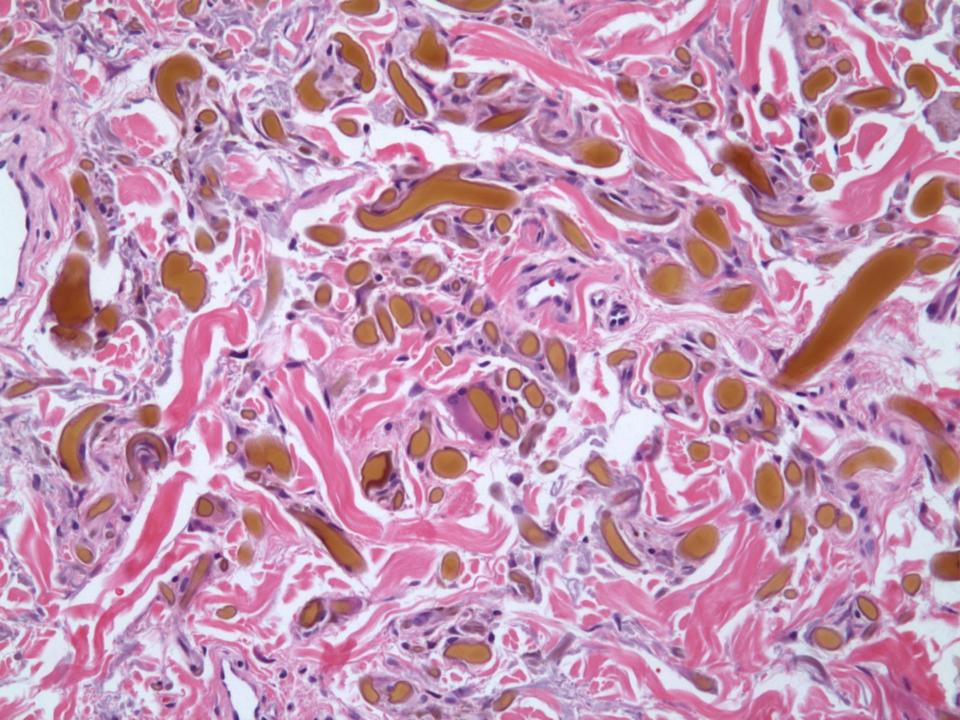

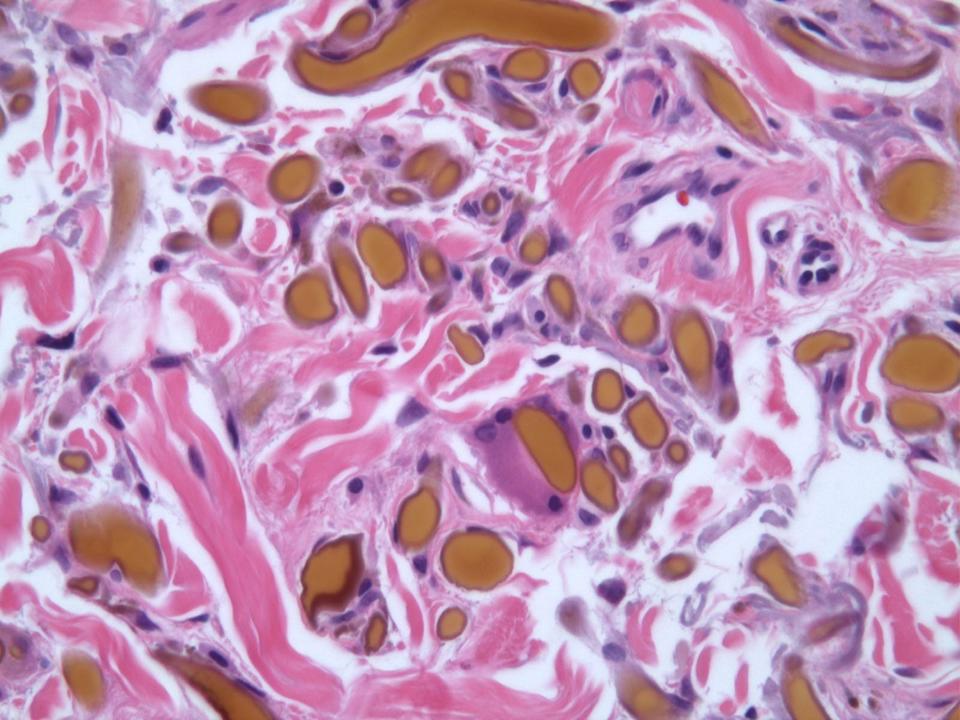

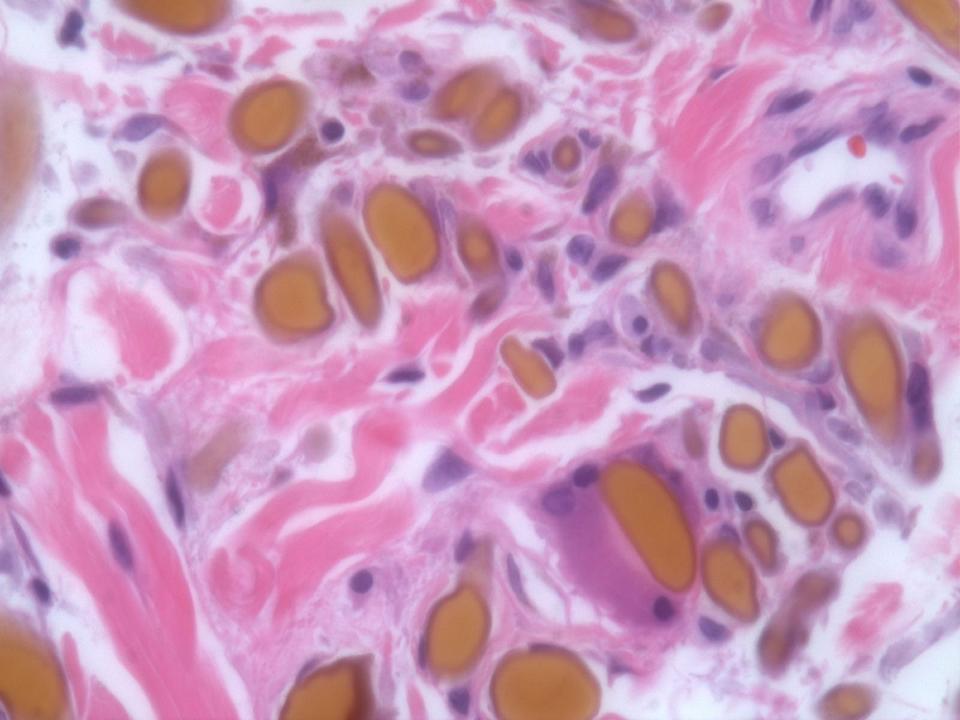

Ochronosis

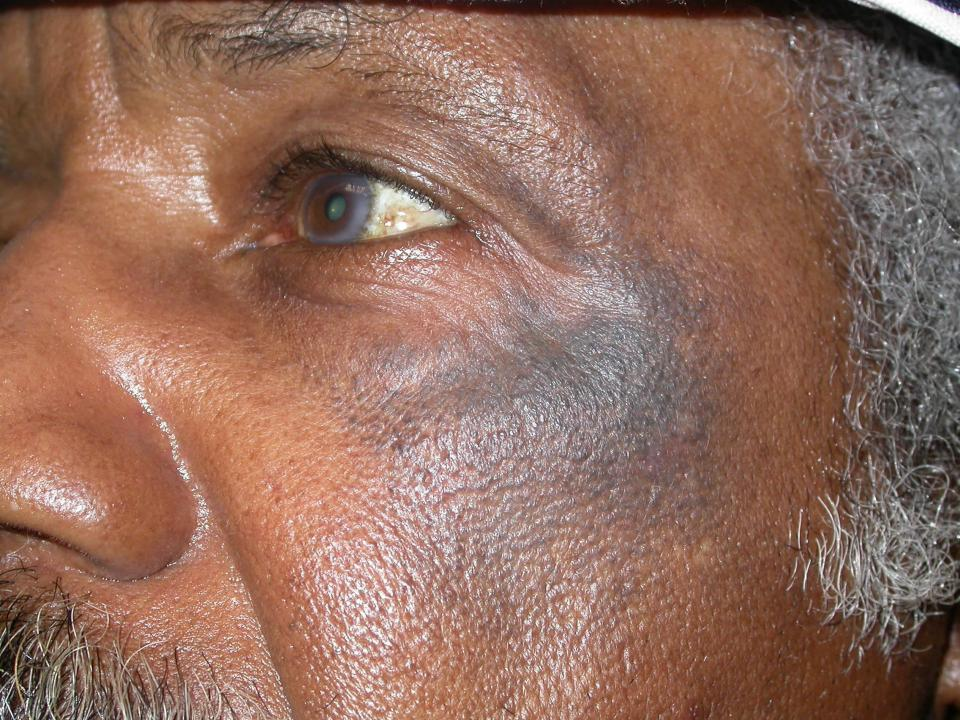

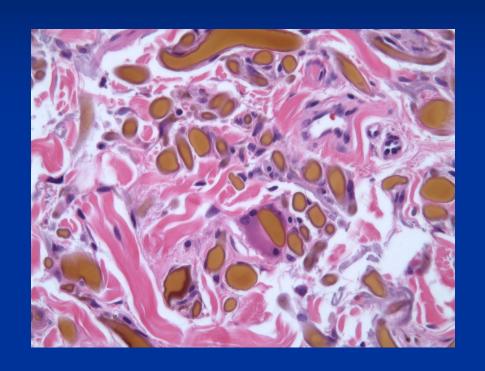

- Banana-shaped brown to ochre-colored deposits
- Minimal inflammatory infiltrate

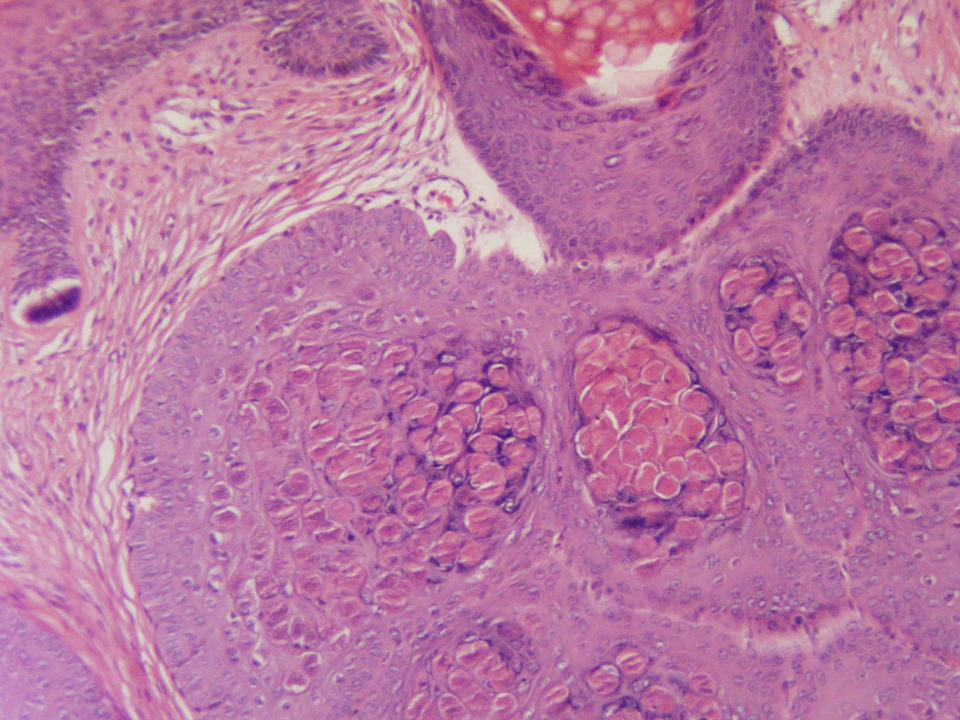

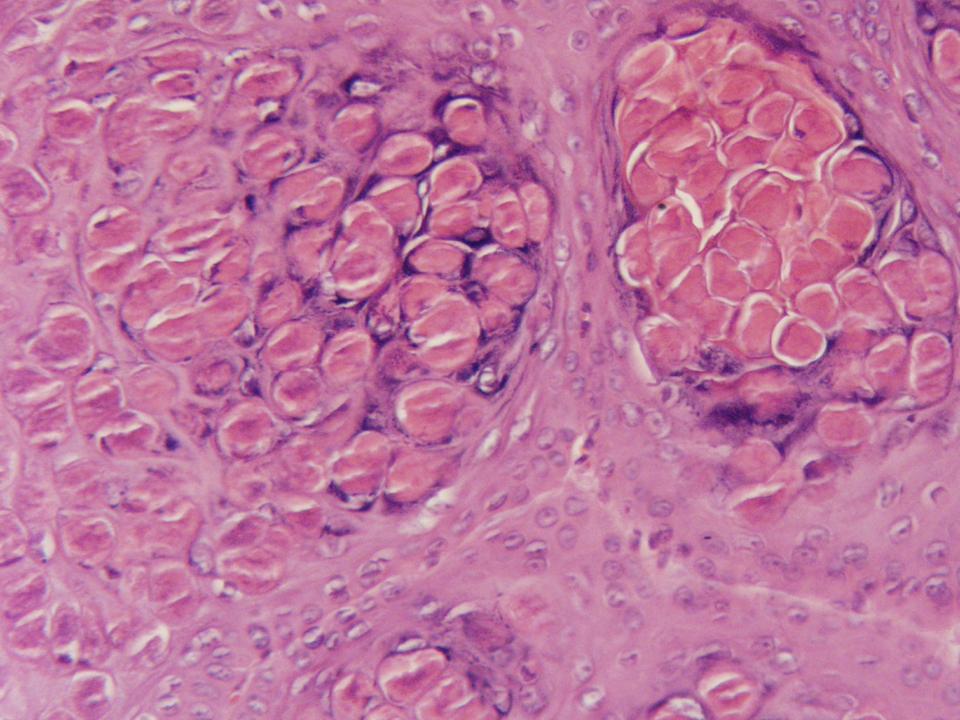

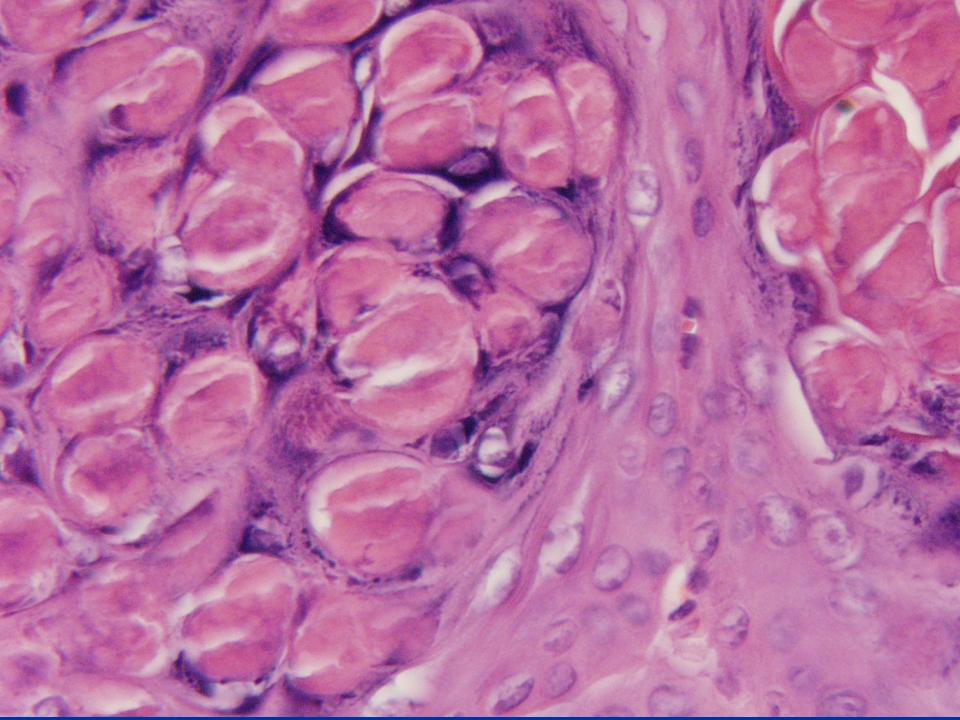

Molluscum Contagiosum

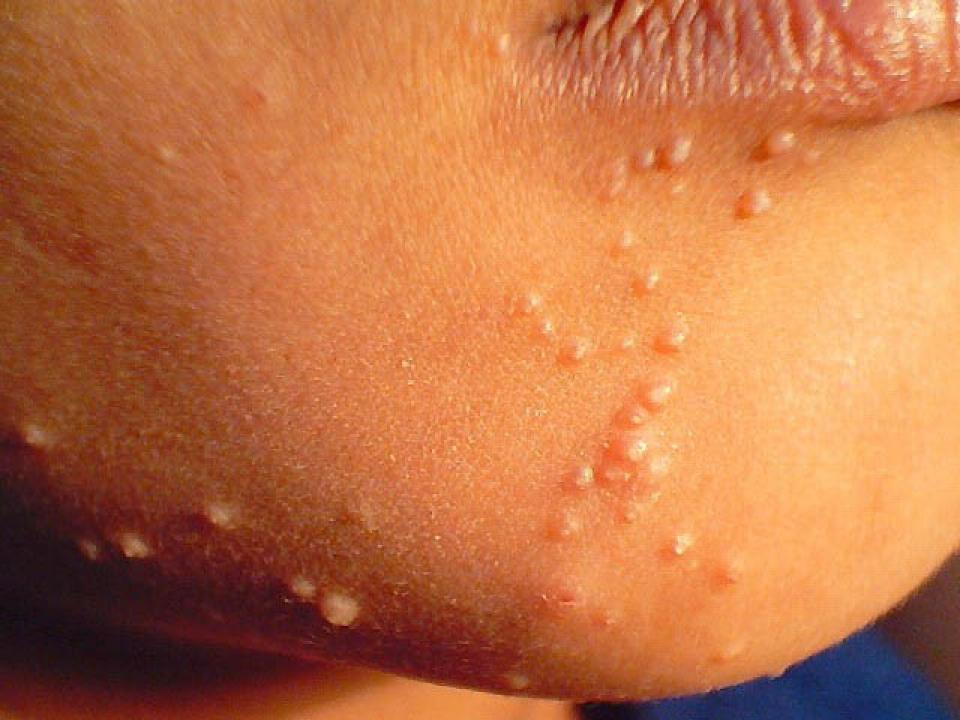

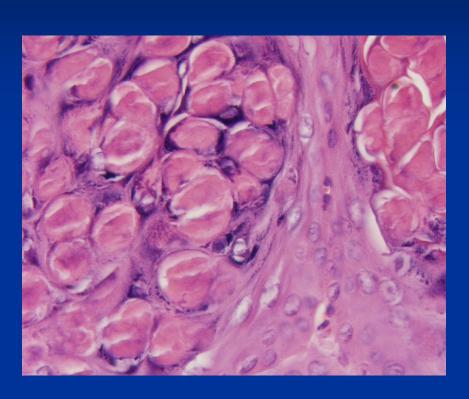

- Eosinophilic intracytoplasmic viral bodies (Henderson-Patterson bodies)
- Compress nucleus

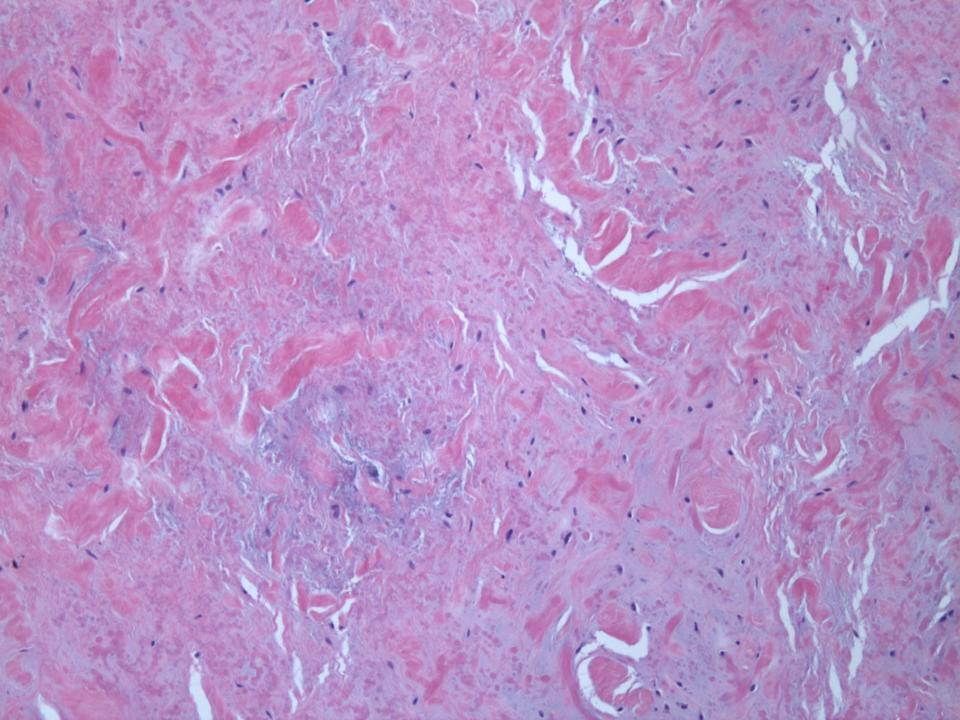

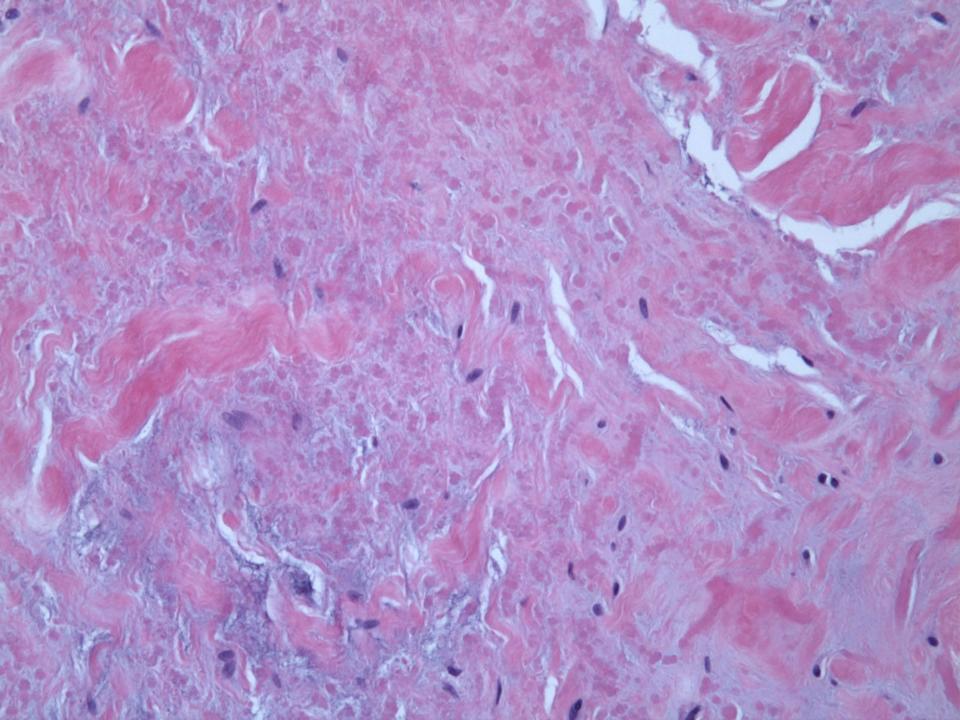

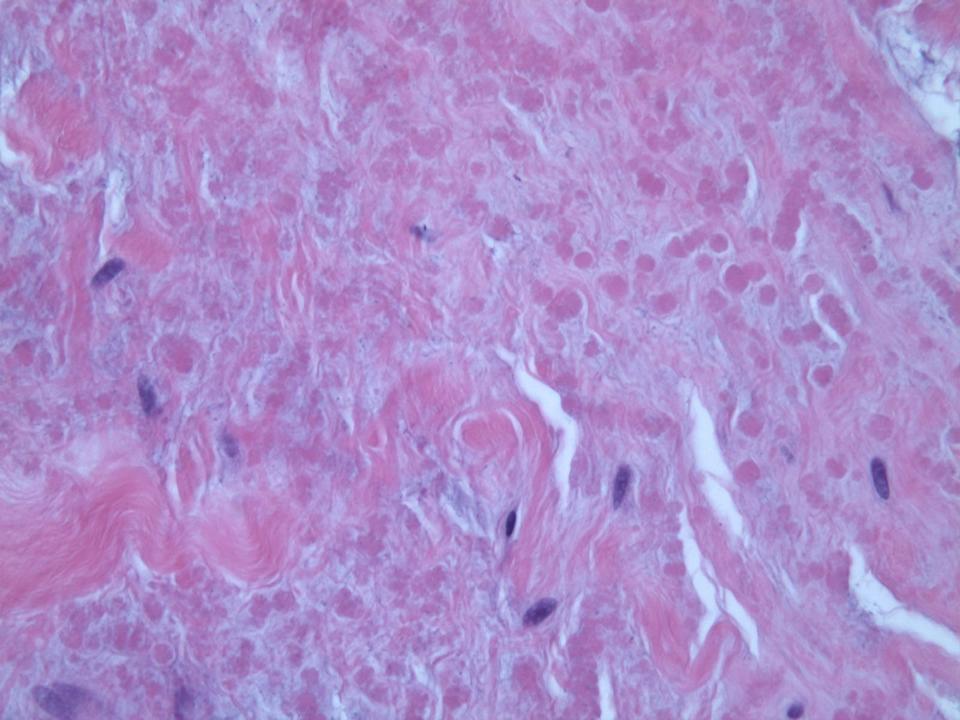

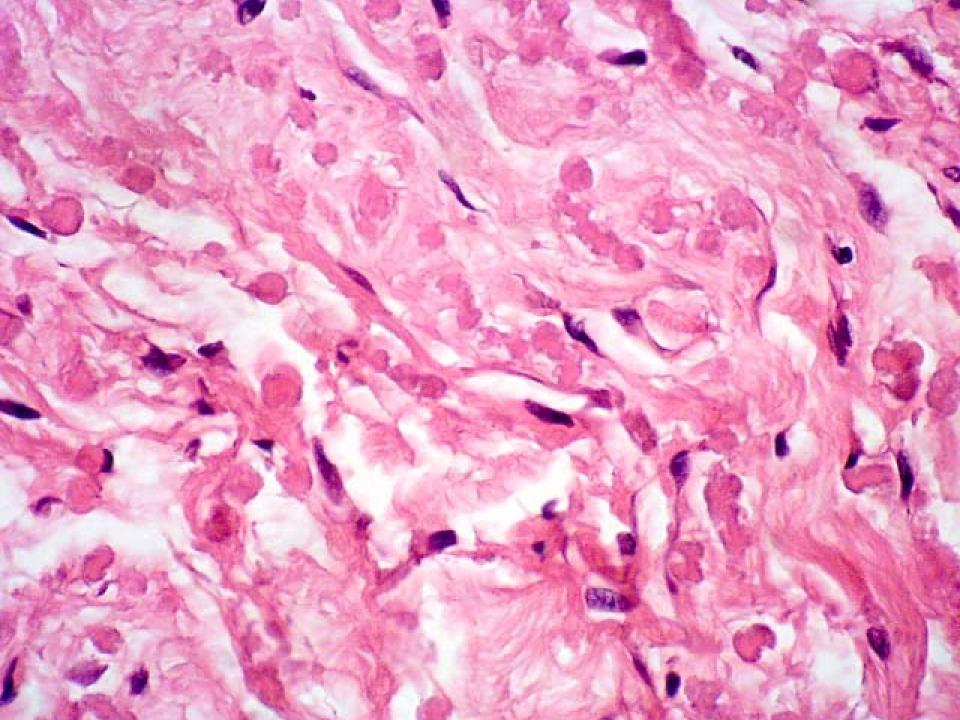

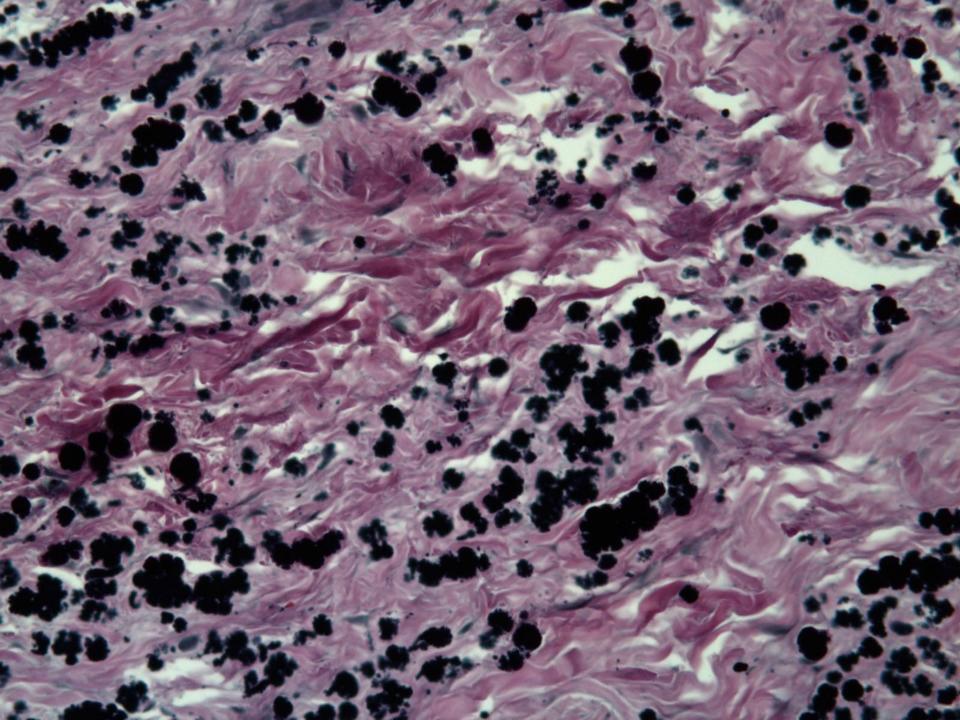

Elastofibroma

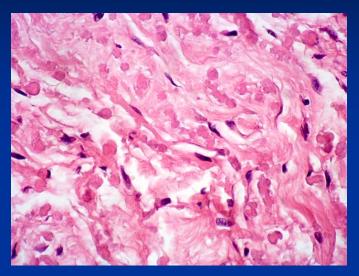

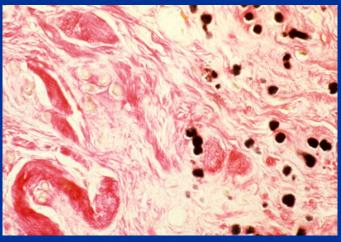

- Altered elastic fibers cut in cross section (Petaloid globules)
- Minimal to absent inflammation
- Elastic stain with dense core with irregular or serrated margins

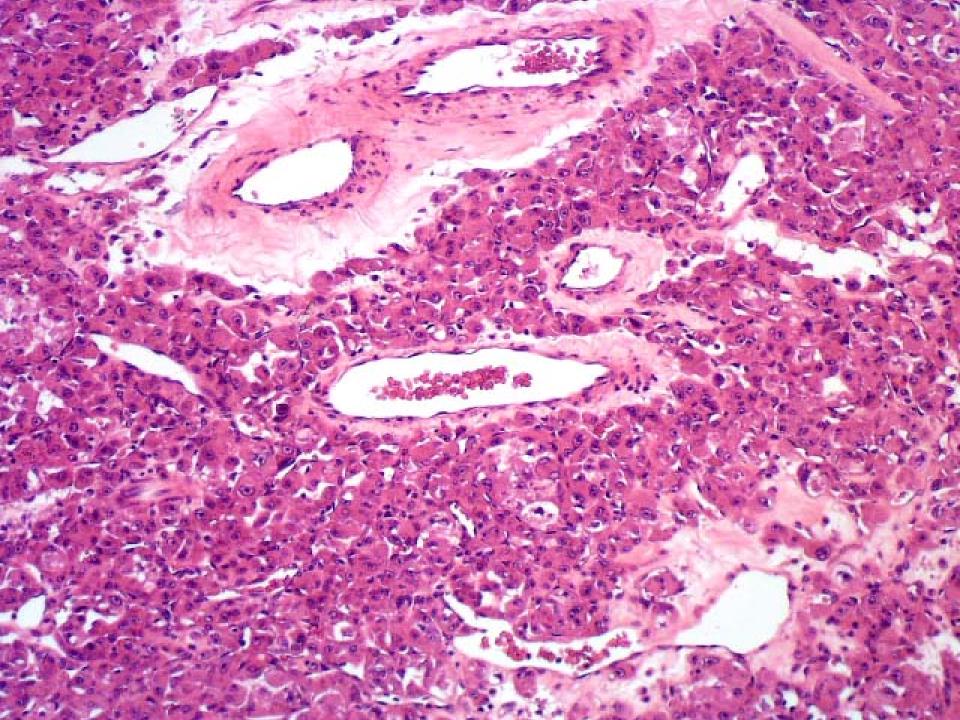

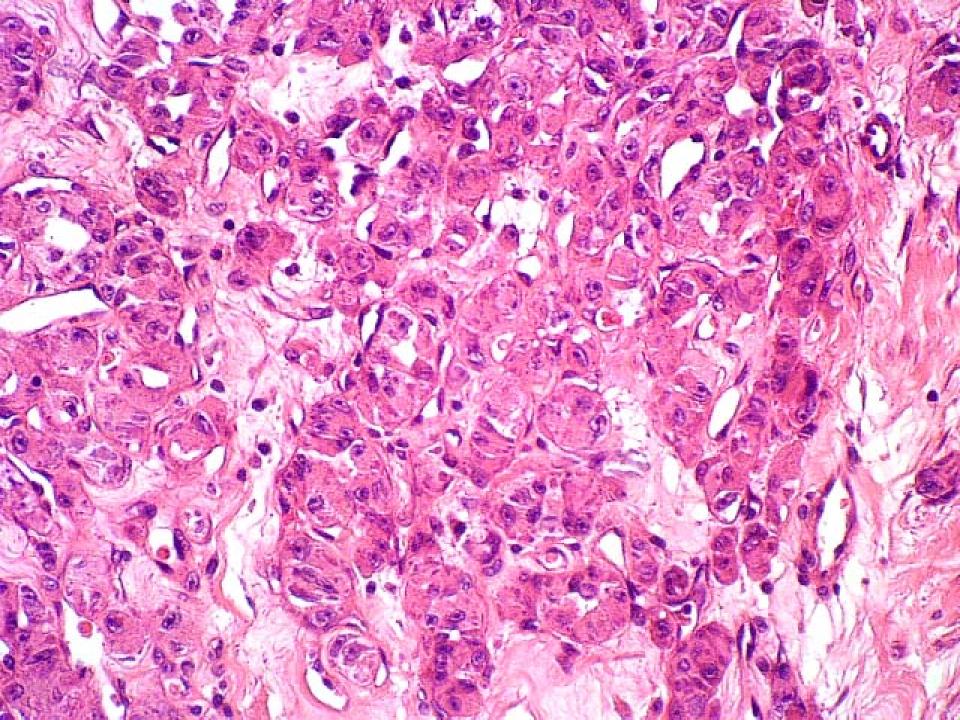

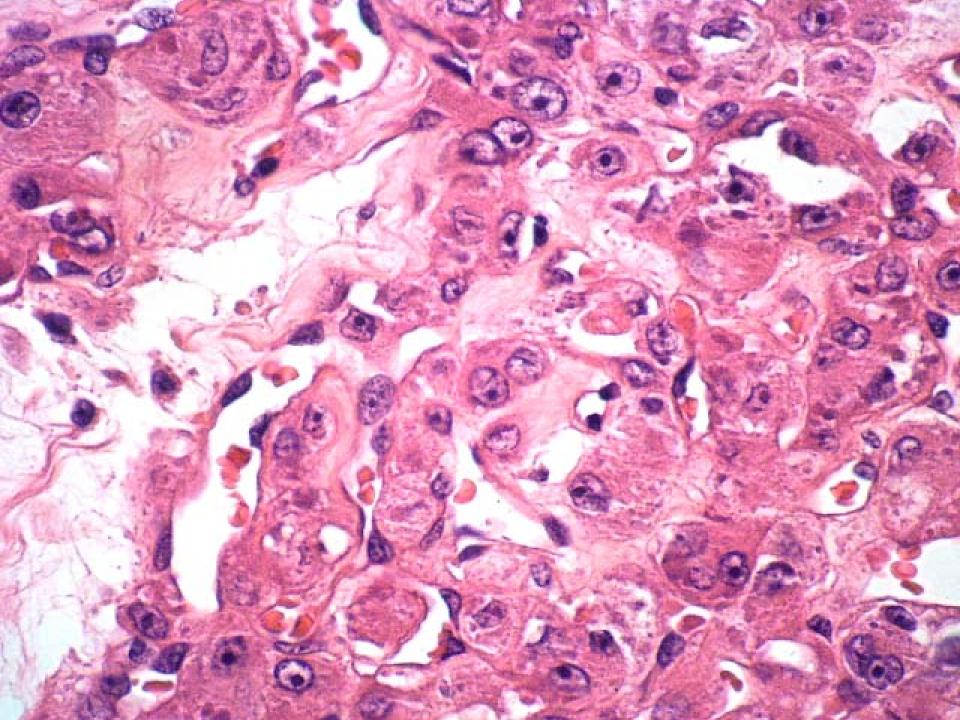

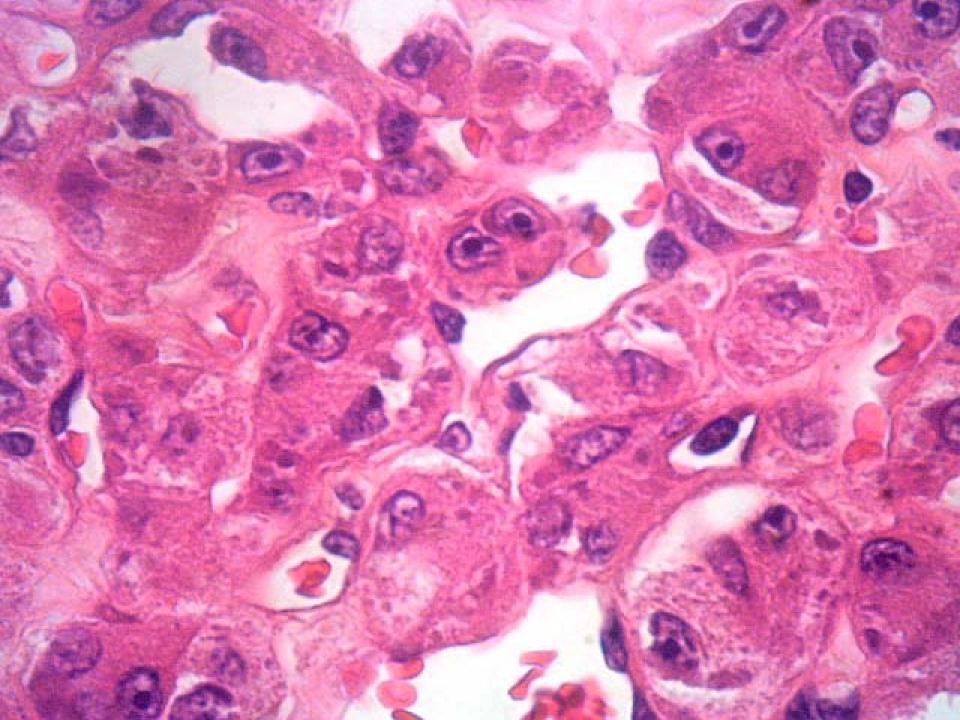

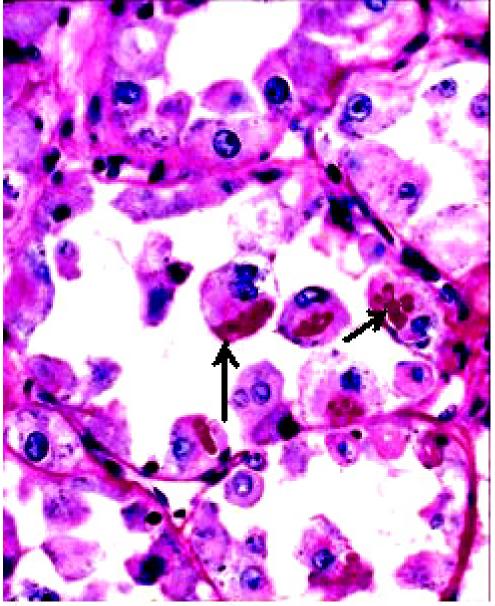

PAS-positive diastase-resistant angular dark-pink cytoplasmic granules

Alveolar Soft Part Sarcoma

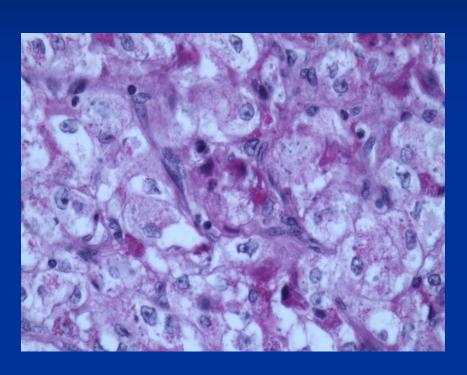

- Nests of polygonal and epithelioid cells
- Abundant eosinophilic cytoplasm
- PAS+DR cells with cytoplasmic granules

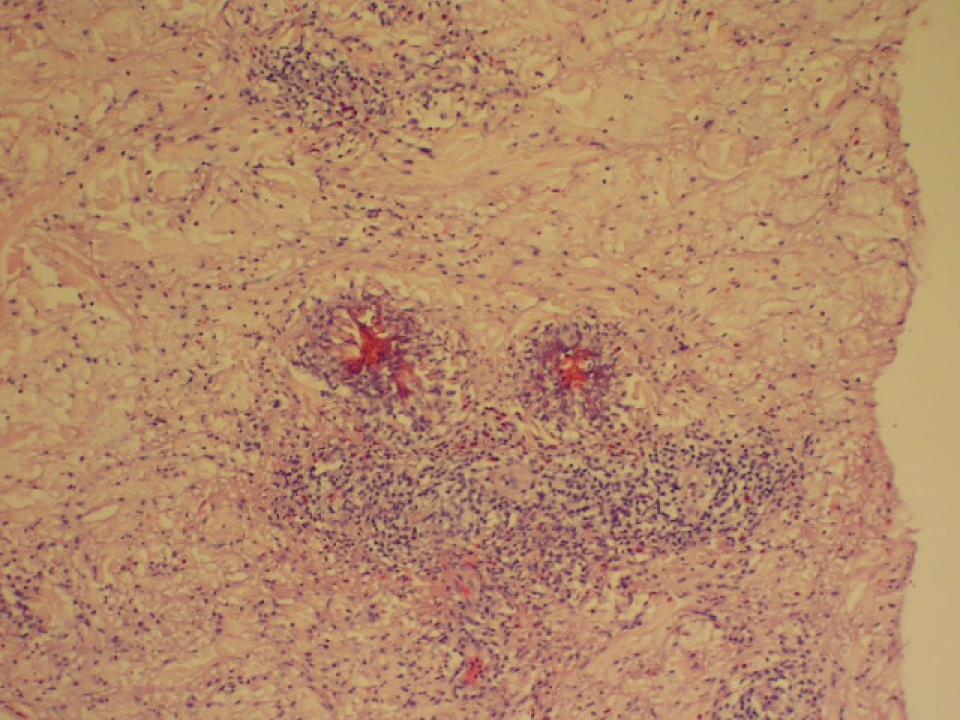

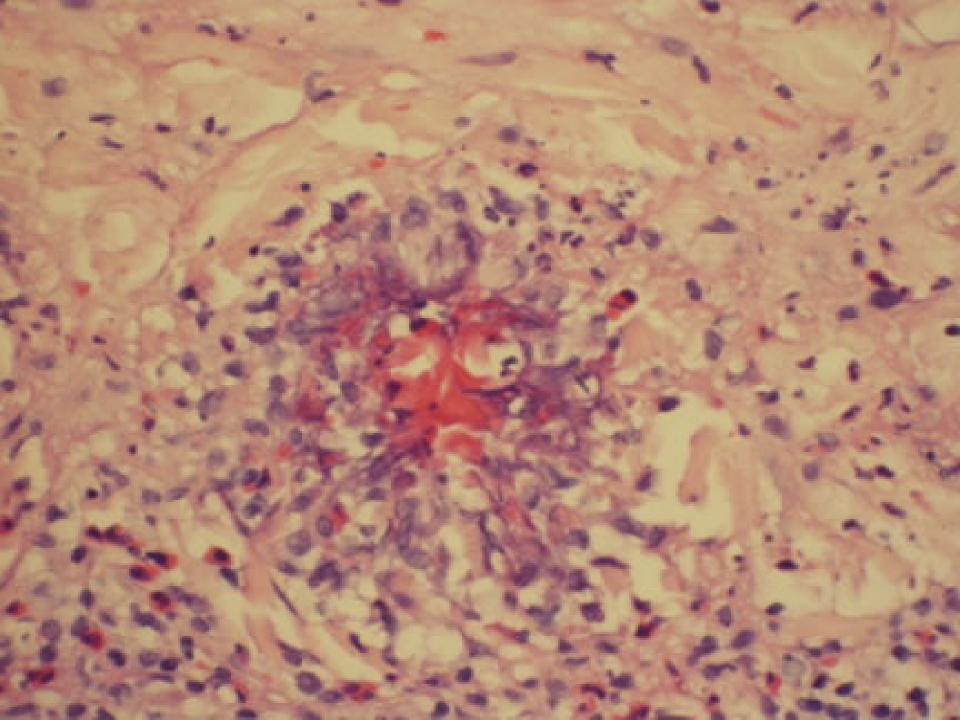

Flame Figure as seen in Well's Syndrome

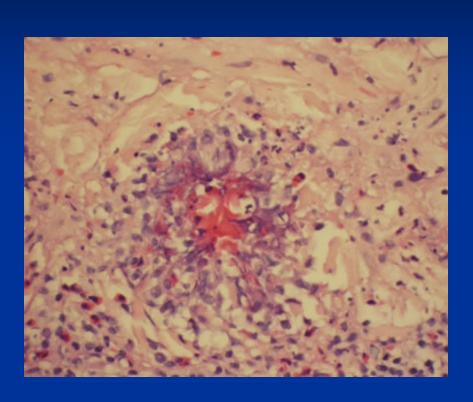

- May be seen in any dermal eosinophilia
- Encrusted eosinophilic granules surrounding collagen fibers

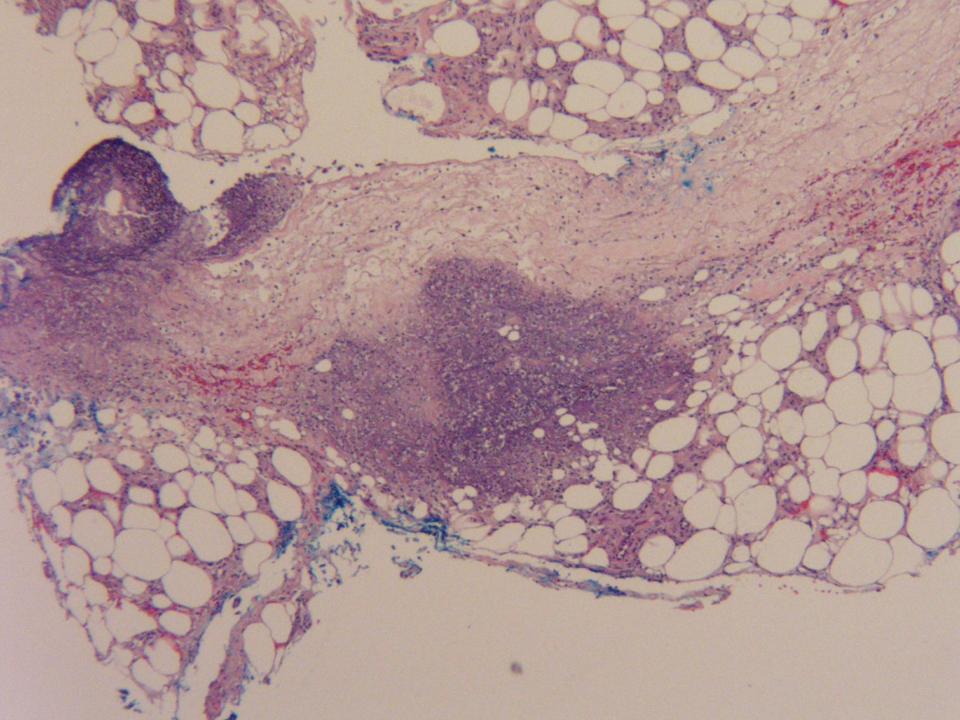

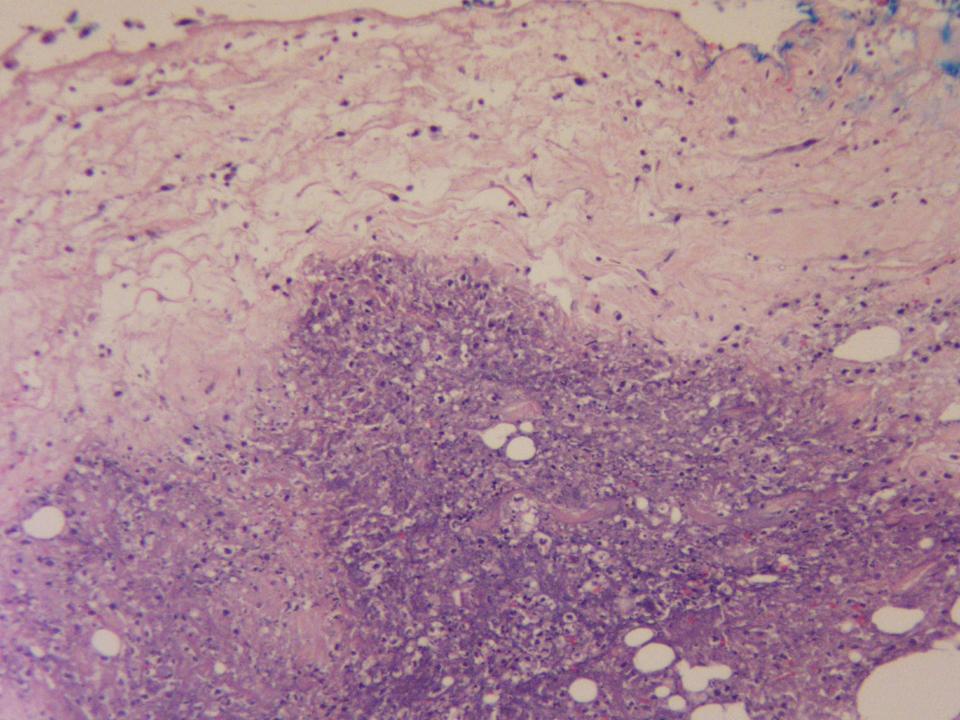

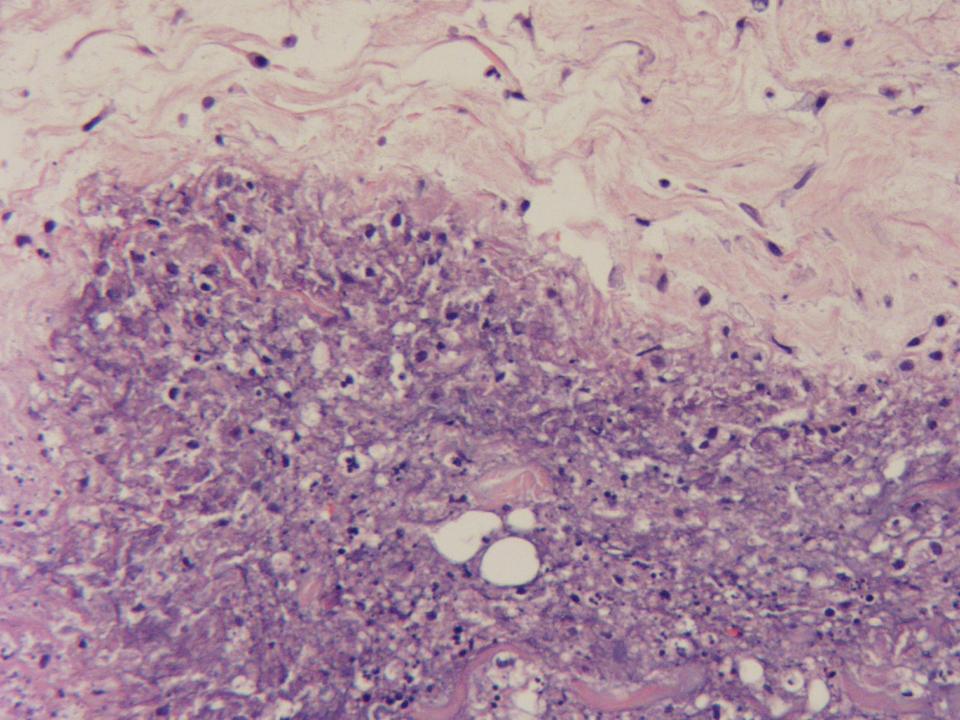

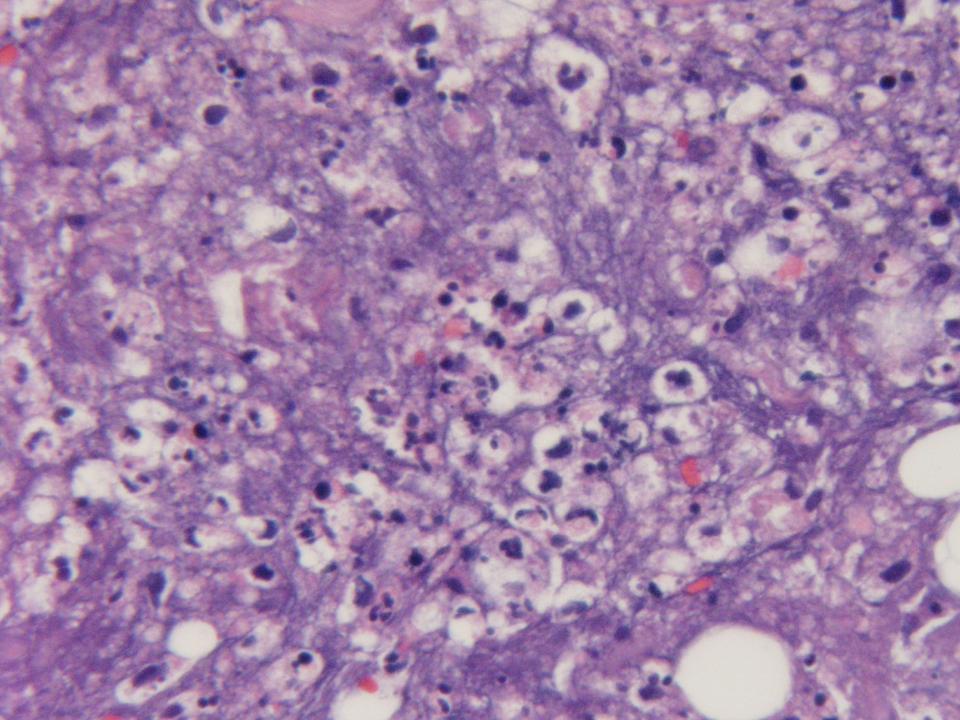

Pancreatic Fat Necrosis

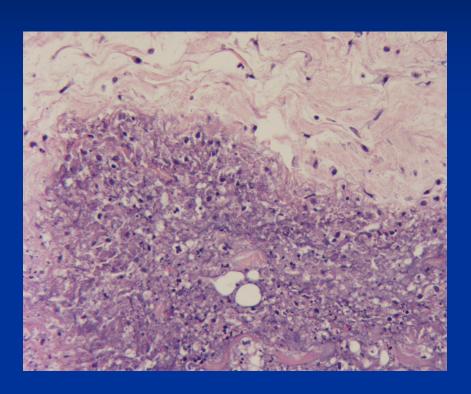

- Liquefactive necrosis
- Saponification with calcification
- Obliteration of the fat
- Clinical correlation

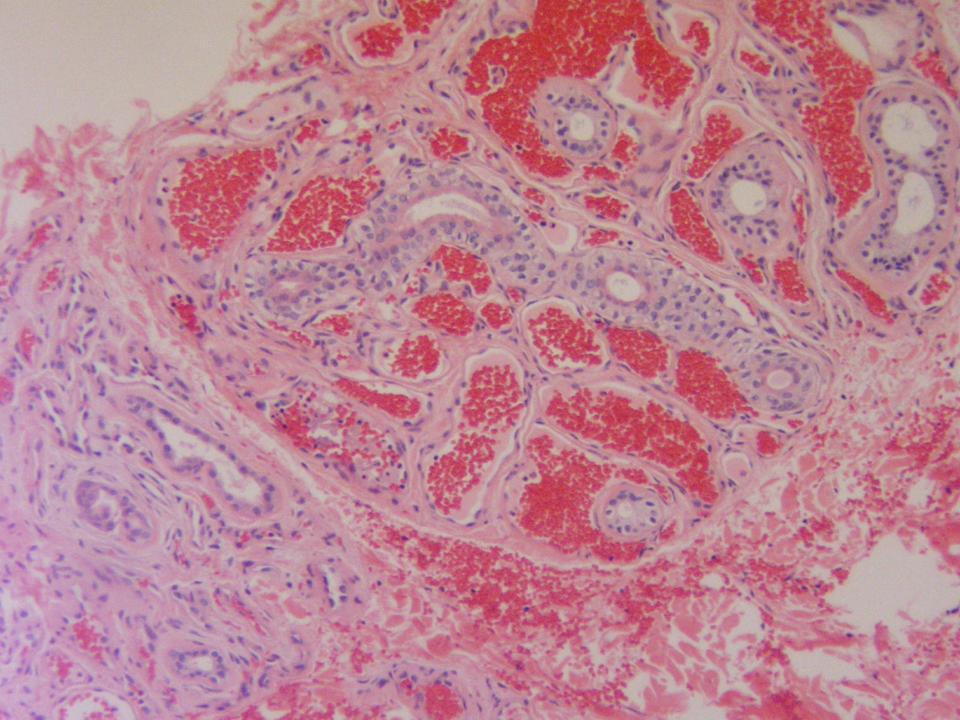

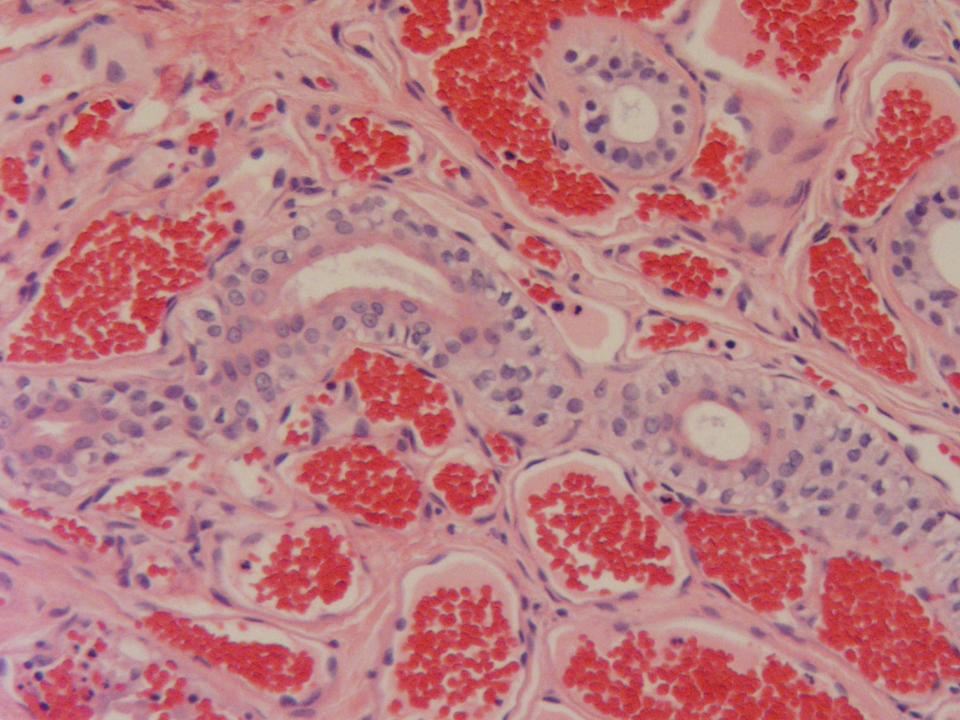

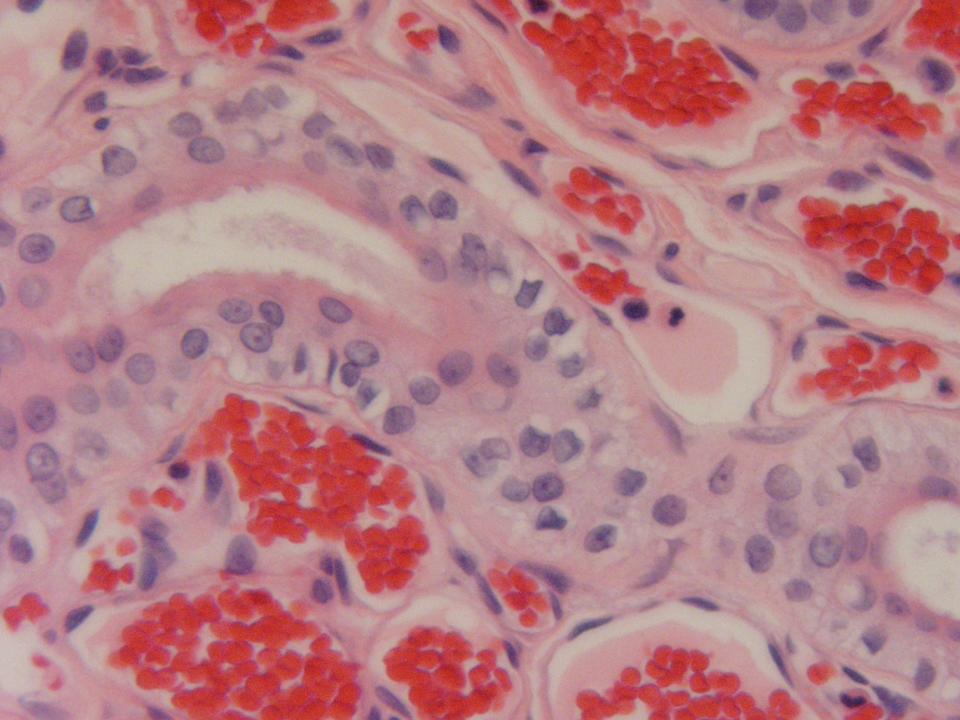

Eccrine Angiomatous Hamartoma

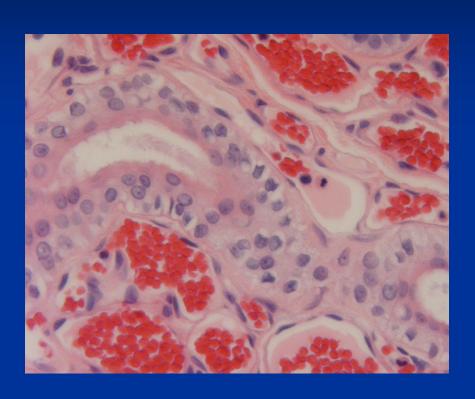

- Intimate association of thin-walled vessels and eccrine ducts
- Clinical correlation

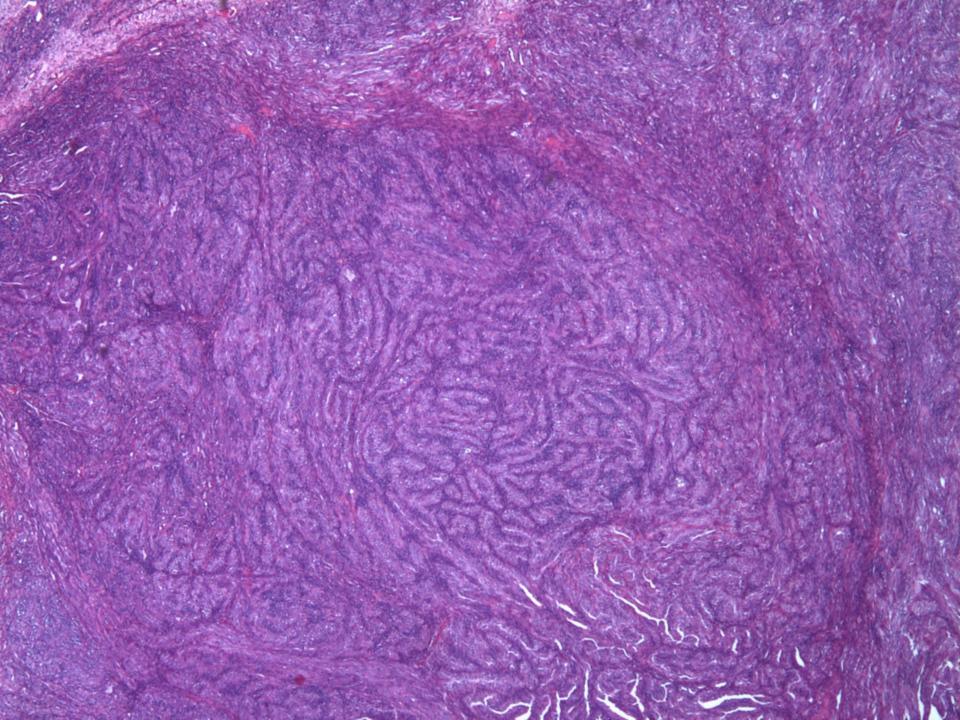

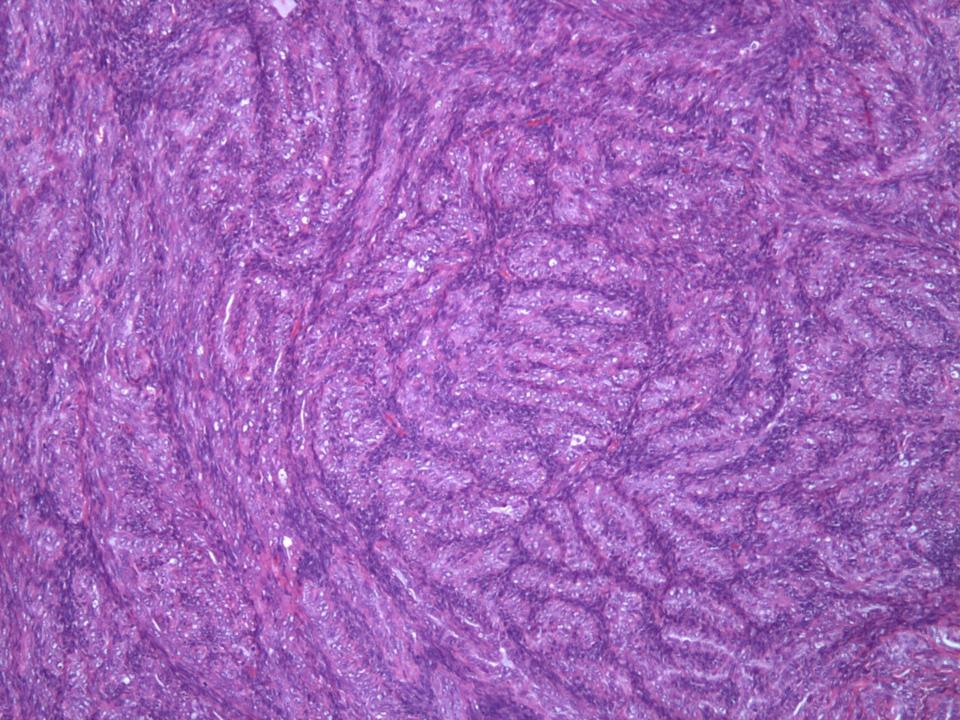

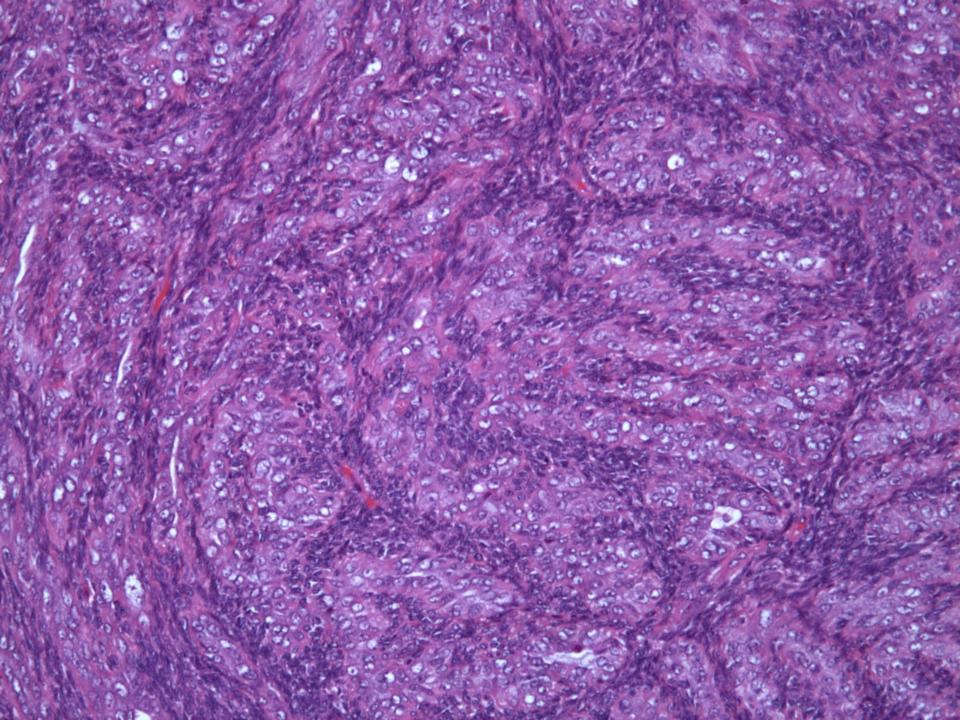

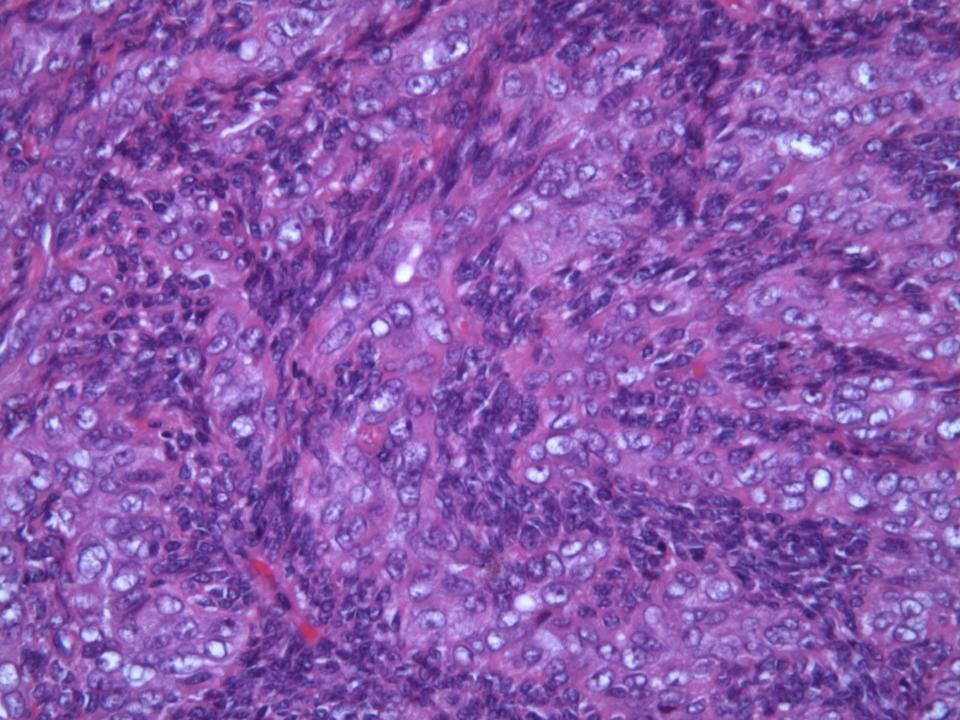

Biphasic Synovial Sarcoma

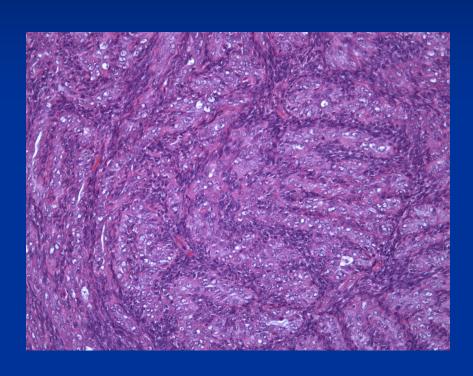

- Nests of epithelioid and spindled cells
- Variable mitotic figures
- Monophasic variants difficult to differentiated
- May need CK and VIM
- FISH for (X;18) fusion of SYT/SSX genes



Instant Pattern Recognition

Paul K. Shitabata, M.D.

Dermatopathology Institute